MP Debray

Femme, 41 ans

Endocardite à staph sur sonde endocavitaire de défibrillation
Végétations sur sonde endocavitaire dans l'OD









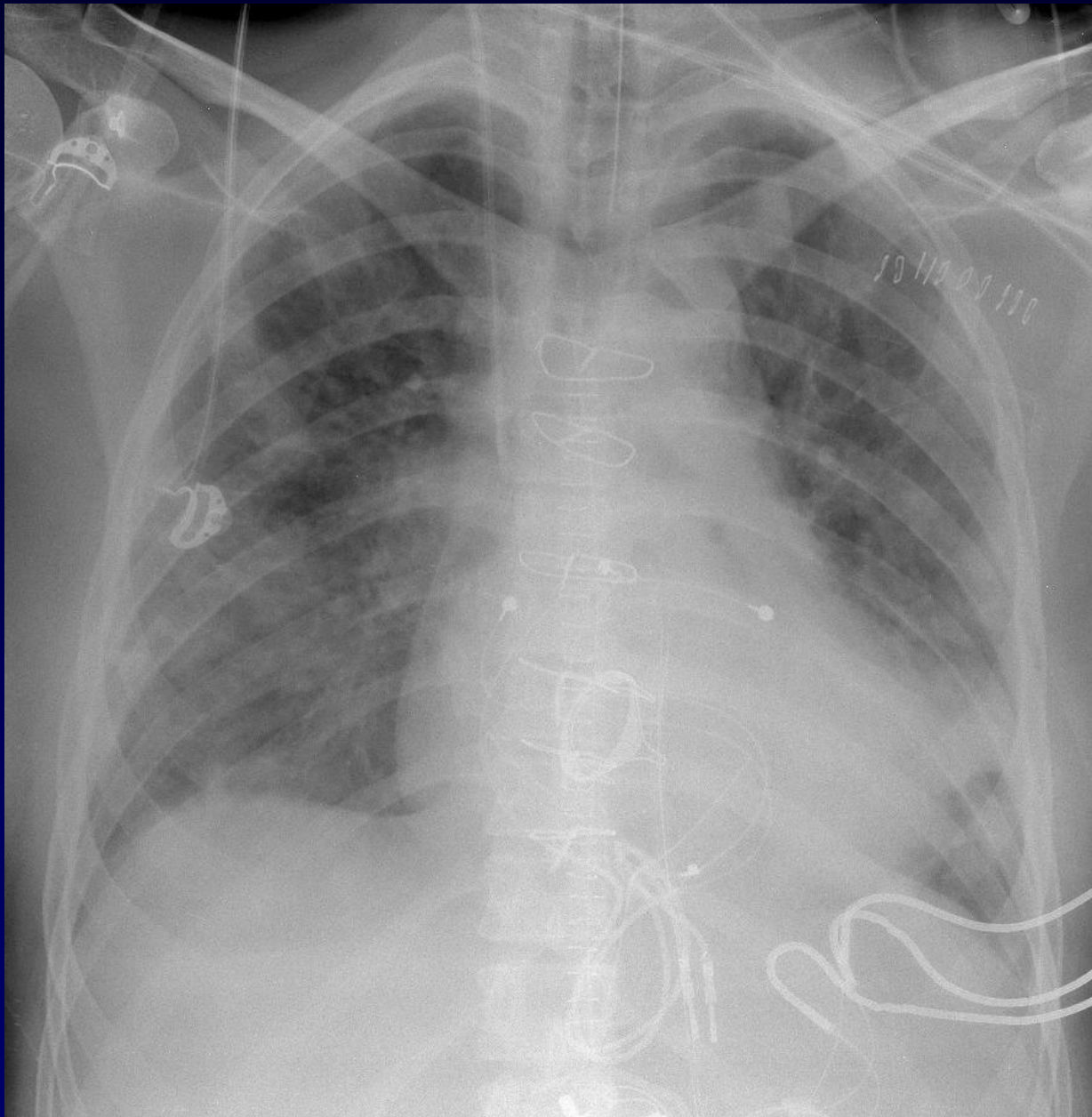

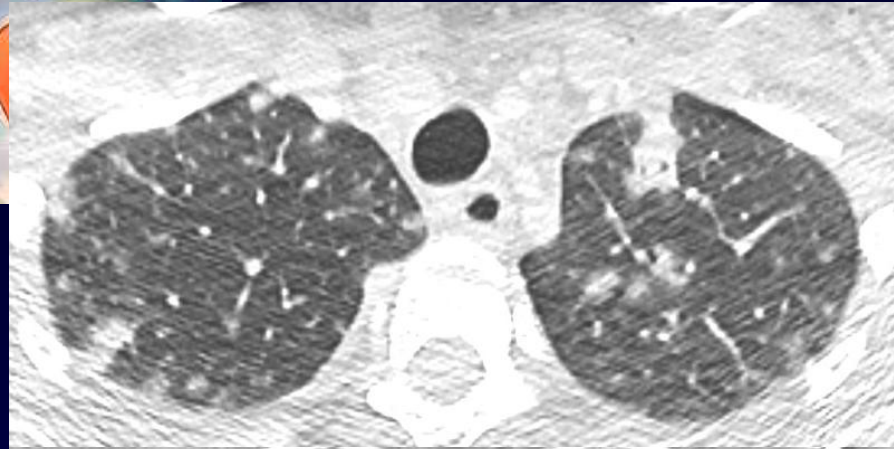

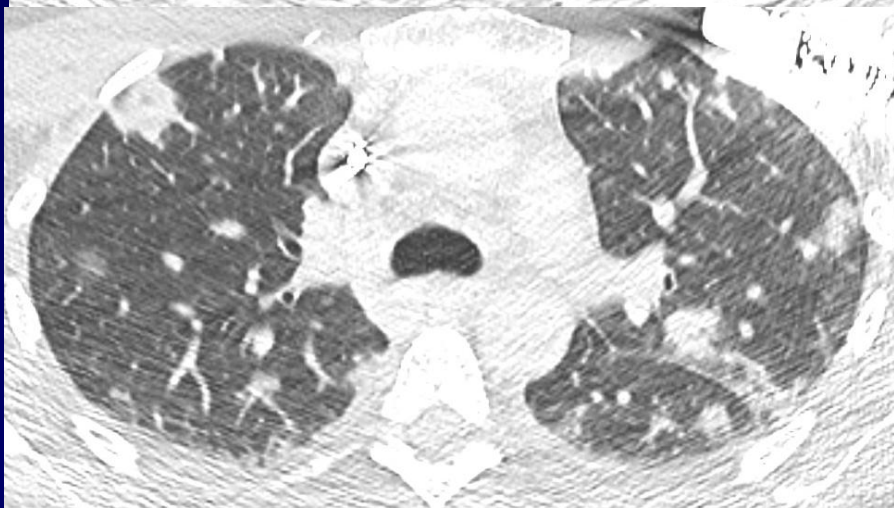

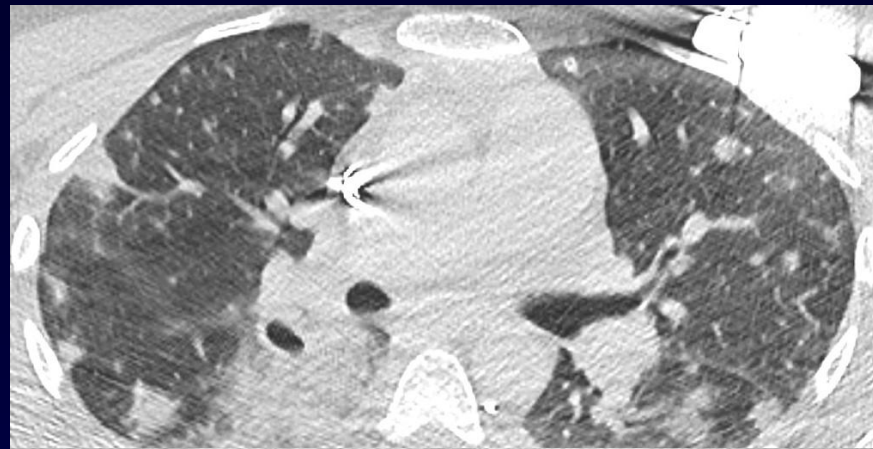

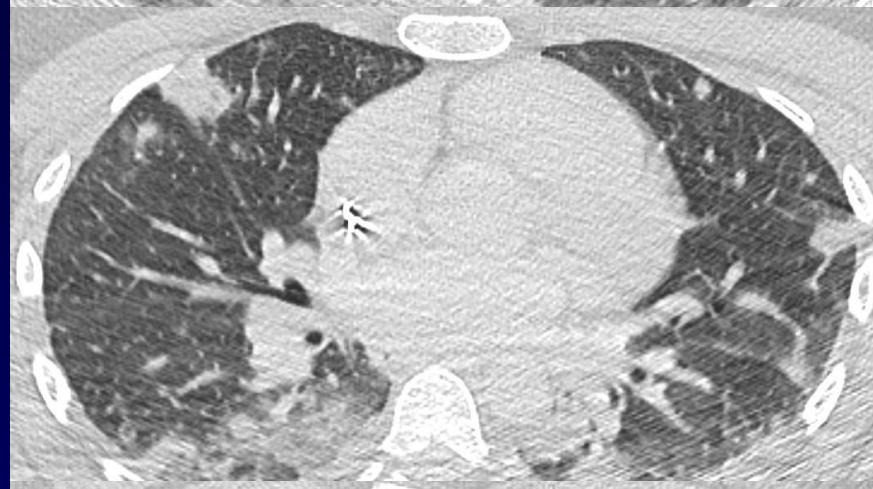

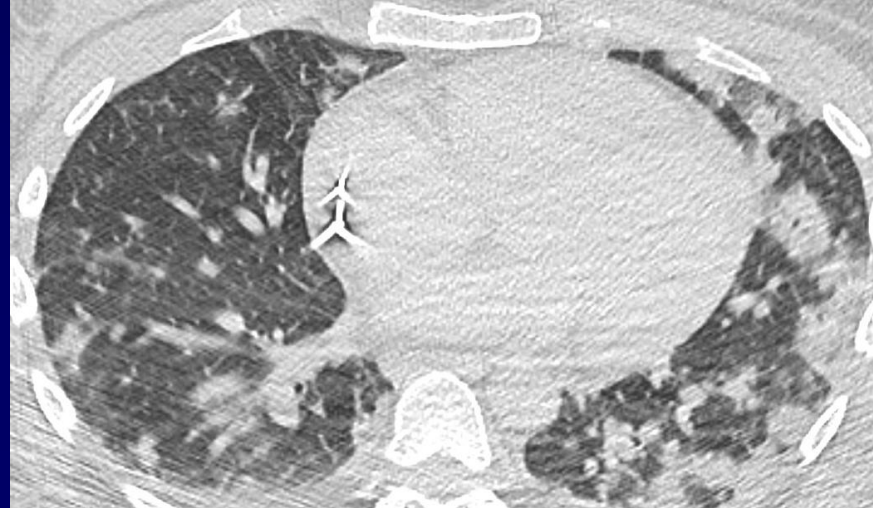

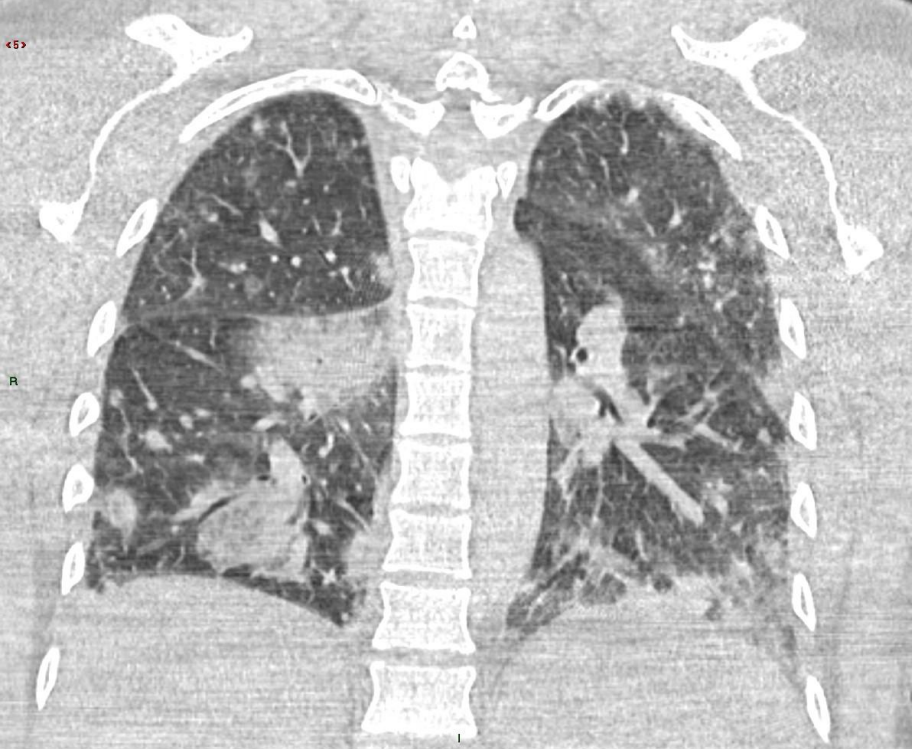

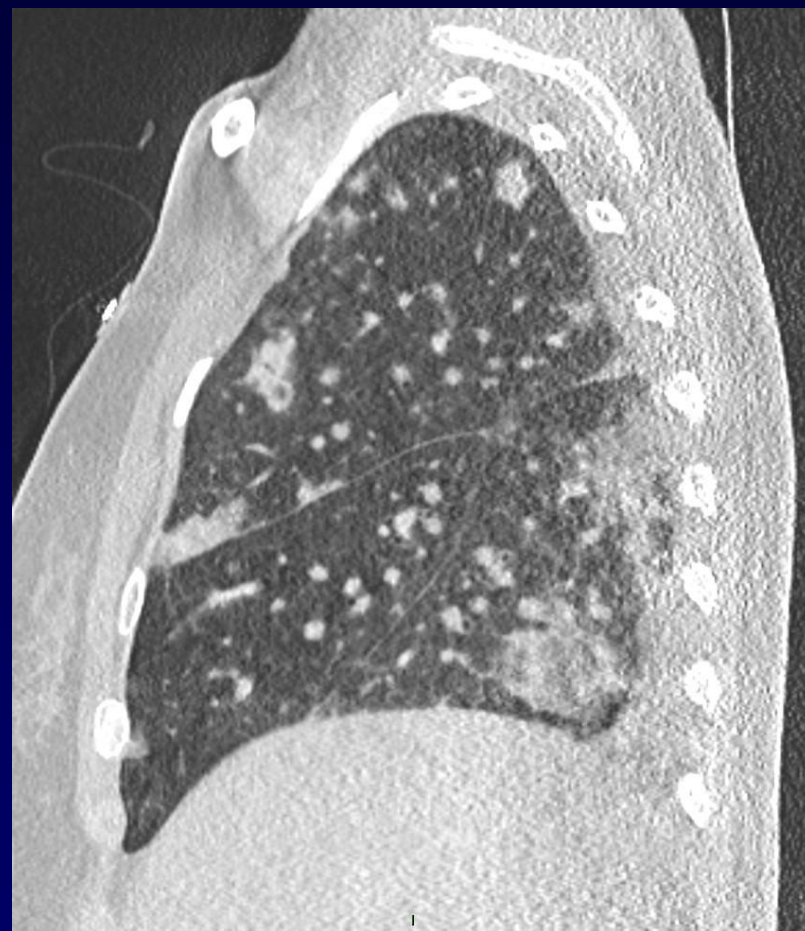

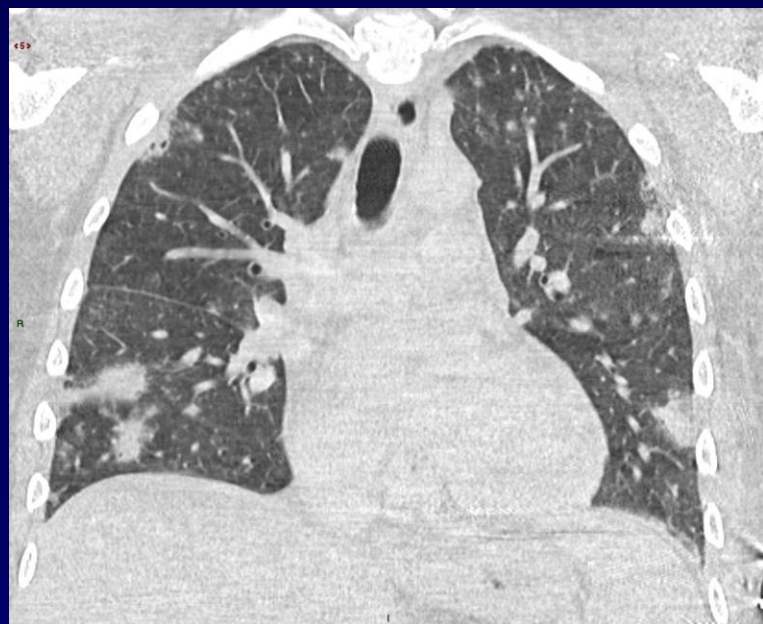

Diagnostic ?



Diagnostic

Emboles septiques sur endocardite droite



Evolution

Antibiothérapie prolongée

Remplacement valvulaire tricuspide

Extraction du défibrillateur et des sondes endocavitaires